Clinical examination of the respiratory system.
Interview, general inspection.
Inspection of chest wall. Palpation as a method of investigation of the patient. Palpation of the chest.

Professor Valeriu Istrati Univ.assist. Oxana Sarbu

Respiratory System

- Airways
- Lungs
- Pleura
- Mediastinum
- Chest Wall
- Respiratory Centers

Pathological Correlation

- Localized Lung Disease
 - Consolidation
 - Cavitation
 - Mass
 - Atelectasis
- Diffuse Lung Disease
 - Emphysema
 - Diffuse airway disease
 - Diffuse alveolar disease
 - Diffuse interstitial disease
- Pleural Disease
 - Pleural effusion
 - Pneumothorax
- Mediastinal Disease
- Respiratory Centers Disease

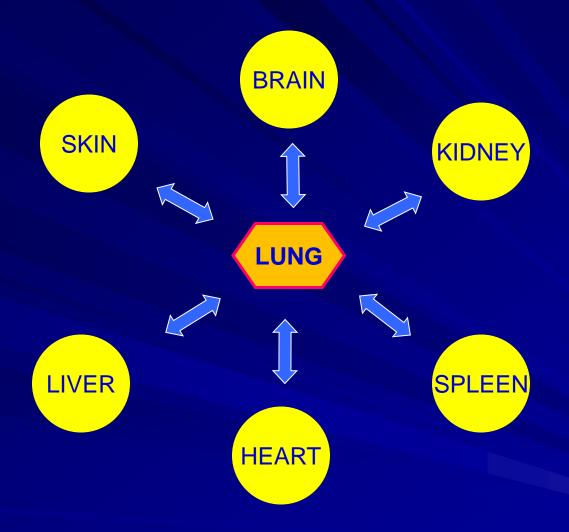

Physical Exam Steps

- Inquiry
- General examination
- Mediastinal position
- Chest expansion
- Chest palpation Voice transmission
- Chest percussion Lung resonance
- Auscultation Breath sounds
- Auscultation Adventitious sounds

The environment

Should be quiet (patient, family, clinic attendants, exam room, surrounding areas)

Should be well lit

Approaching a Patient

Have a name badge or ID card visible to the patient – you can see their name they should be able to see yours!

ALWAYS STAND TO THE RIGHT OF THE PATIENT!!

Acknowledge: Always knock on a door or make yourself known at the curtain.

Introduce: and shake the patients hand – introduce yourself to family members who maybe present too.

Duration: Give a timeline – be Specific and adhere to it.

Explain: what you are going to do

Privacy: Close curtains and maintain patient dignity

Thanks: Always!

Avoid using a patients bed, pillow or personal bedside tables

-Remember the floor is not Sterile. Do not put their stuff or hospital stuff on the floor.

Clinical Skills Session Cardio 26/08/08

Inquiry

- Complaints
- Disease history
- Unfavorable labor conditions, industrial hazards
- Harmful habits
- Past illnesses
- Allergies
- Family history

Main Complaints in RD

- Dyspnea
- Cough
- Expectorations
- Bloody expectorations (Hemoptysis)
- Pain (chest pain)
- Fever

DYSPNEA

DYSPNEA

is understood the subjective difficult or labored breathing.

is determined as changes of the respiration rate, depth and rhythm.

DYSPNEA (patient)

- My chest feels tight
- I cannot take a deep breath
- I feel like I have a pillow over my mouth
- I am smothering

Physiological Dyspnea can be caused by heavy exercise, emotions.

Purely subjective Dyspnea can occur in hysteria, thoracic radiculitis.

DYSPNEA (cont)

- ACUTE (pulmonary embolism, asthma)
- CHRONIC (COPD, CHF)
- TACHYPNEA RR > 20 BR/MIN
- BRADYPNEA RR < 8 BR/MIN (drugs, agonal)
- PND PAROXYSMAL NOCTURNAL DYSPNEA sudden onset during night (CHF)

We can distinguish three types of dyspnea by the prevalence of breathing phase:

Inspiratory

Expiratory (typical for obstructive respiratory diseases)

Mixed

Etiologies of dyspnea

Inspiratory Dyspnea

Mechanical obstruction of the upper respiratory ducts

Expiratory Dyspnea

in case of narrowed lumen of the fine bronchi and bronchioles due to inflammatory edema or spasms - for example in bronchial asthma and COPD. Main respiratory muscles involved in respiration are: intercostal, diaphragm, partly abdominal ones.

Accessory respiratory muscles: sternocleidomastoideus, trapezius, pectoralis major et minor.

Mixed Dyspnea

1. In cardiovascular diseases

Respiratory Diseases

- 2. Significant decrease in the respiratory surface of the lungs
- Lung compression by liquid or air, accumulated in the pleural cavity,
- Decreased pneumatization of the lung in pneumonia, athlectasis, infarction.

3. Embolism or thrombosis of the pulmonary artery

4. Acute edema of the lungs, bronchiolitis in children lead to heavy mixed Dyspnea, often followed by asphyxia (called suffocation).

5. Sharp contraction of the trachea and a large bronchus (stridulous respiration).

So, inspiration is difficult in:

obstruction of the upper respiratory ducts (trachea)

Expiration is difficult in:

obstruction (narrowed lumen) of the fine bronchi and bronchioles

And, mixed Dyspnea is met in:

- Sharp contraction of the trachea or a large bronchus
- Decreased pneumatization of the lung due to pneumonia, athelectasis, infarction, lung compression, edema of the lungs
- Cardiovascular diseases (because the congestion in lesser circulation or pulmonary artery thrombembolism)

Orthopnea

The patient has dyspnea in supine position (lying position), gets some relief by sitting or standing up.

That's why he is sleeping in sitting position (or with 2-3 pillows).

Usually met in patients with left ventricular failure, obstructive lung diseases.

Orthopnea is considered a patient's forced position.

Wheezing

■ is a type of dyspnea, characterized by pronounced respiratory sounds that may be audible at a distance from the patient, specific in lower airways obstruction.

WHEEZING

- ASTHMA
- BRONCHITIS
- VOCAL CORD DYSFUNCTION
- FOREIGN BODY ASPIRATION
- INFECTIONS –CROUPLARYNGITIS

- CONGESTIVE HEART FAILURE
- COPD
- CYSTIC FIBROSIS
- FORCEDEXPIRATION INNORMALSUBJECTS

NOT ALL THAT WHEEZES IS ASTHMA

COUGH

Cough

is a complicated reflex act, a defense reaction aimed at clearing the larynx, trachea or bronchi from mucus or foreign material (by ciliated epithelium).

Is produced after irritation of specific reflexogenic receptors

Reflexogenic zones (cough receptors):

tracheal bifurcation,
branching points of the bronchi,
pleura,
interarythenoid space of the larynx,
nose.

Stimuli of cough receptors

- Physical (dusts, foreign bodies and hot, cold air).
- Chemical (chemical substances)
- Biological (mucus). An inflamed bronchial mucosa produces a secretion which acts on the sensitive reflexogenic zones in the respiratory mucosa, which activates coughing reflex.

DESCRIBE THE COUGH

- PRODUCTIVE NONPRODUCTIVE (Dry)
- ACUTE CHRONIC (> 3 month in 2 yrs)
- TIME OF DAY
- PRECIPITANTS RELIEF
- BLOODY NON BLOODY
- BARKING HACKY (dry cough)
- Whooping

Cough

- Nonproductive = unproductive
 - Not effective in bringing up sputum
 - "Dry cough"
- Productive
 - Effective in bringing up sputum
 - "Wet cough"

Cough etiology

SYMPTOM

MORNING

NOCTURNAL

NON-PRODUCTIVE

RECUMBENT

BARKING

PRODUCTIVE

BLOODY

WHOOPING

Evening

ETIOLOGY

CHRONIC BRONCHITIS, LUNG ABSCESS, cavernous tbc ASTHMA, CHF, TBC, LmGran IntLD, Tumor, pleurisy, laryngitis SINUSITUS, CHF, REFLUX CROUP, LARYNGEAL INFECTIOUS, TBC, CR, ABSCES TUMOR, CHF, TBC **COMPRESSED TRACHEA TBC**

EXPECTORATIONS

- Materials from the air passageways leading to the lungs, brought with coughing
- Are called sputum

Expectorations (sputum)

It is important to appreciate:

- Amount of sputum (during one fit or entire day)
- Timing time of the day during which most sputum is expectorated (morning, evening)
- Color, odor of the sputum.
- Character: mucoid, purulent.
- Bacteriological and microscopic exams

SPUTUM - WHAT ARE ITS CHARACTERISTICS?

- Yellow-green (PNEUMONIA, BRONCHIECSTAIS)
- Rusty (PNEUMOCCOCAL PNEUMONIA)
- Anchovy paste (AMEBIASIS)
- Pink blood tinged (EPISTAXIS, BRONCHITIS)
- Frothy (CHF)
- Bloody (MALIGNANCY, BRONCHIECSTASIS, PULMONARY RENAL SYNDROME)
- Smell foul? (ANAEROBIC LUNG ABCESS)
- Sandlike (BRONCHOLITHIASIS)
- Black COAL DUST INHALATION (carbune)

HEMOPTYSIS

Hemoptysis

 expectoration of bloody sputum, arising from the oral cavity, larynx, trachea, bronchi, or lungs

HEMOPTYSIS - REQUIRES CAREFUL QUESTIONING

This symptom usually denotes a serious illness:

- TBC,
- TUMOR,
- BRONCHIECSTASIS,
- Pulmonary Embolism,
- CARDIAC DISEASE

THE PATIENT SHOULD BE QUESTIONED CAREFULLY REGARDING

- HOW MUCH blood (thin streaks or diffuse),
- FREQUENCY
- The character of blood (jelly-like, foamy, scarlet, rust).
- Weight loss.

Look for the origin of bleeding (pulmonary, cardiovascular, cancer, thrombosis of the PA) – using paraclinical methods.

CLUES TO DIFFERENTIATING HEMOPTYSIS FROM HEMATEMESIS

HEMOPTYSIS

<u>HEMATEMESIS</u>

COUGH

FROTHY (spuma)

COLOR- BRIGHT RED

PUS

DYSPNEA

RESPIRATORY OR CARDIAC DISEASE

NAUSEA - VOMITING

NOT FROTHY

COFFEE GROUNDS

FOOD

NAUSEA

GI DISEASE

CHEST PAIN

Chest pain

- Origin of the chest pain could be:
- Respiratory diseases :
- 1. In pleura irritation (pneumonia, tbc, pleurisy)
- 2. In tracheobronchitis retrosternal, during cough
- 3. Bronchopulmonary cancer
- Chest wall (myositis, intervertebral neuritis, broken ribs, osteochondritis, breast)
- Cardiovascular diseases (angina, myocarditis, TPA, pericarditis, dissecting aortic aneurysm)
- Digestive diseases (Hiatus hernia, cholelythiasis, reflux esophagitis)

Chest pain - Causes

Cardiovascular Respiratory GI Other					
A : DE O I :: OI (II /	Cardiovascular	Respiratory	GI	Other	
MI Pneumonia Oesophageal musculoskeleta Variant angina Pneumothorax spasm Psychogenic	Variant angina Syndrome X Aortic dissection Thoracic aneurysm Myo-	Pneumothorax Acute asthma Pneumomedia stinum	spasm Hiatus hernia PUD Biliary colic	Costochondritis Cervical	

For establishing the etiology of pain is useful to determine its characteristics:

- location
- character (piercing, acute)
- intensity
- duration
- irradiation
- the precipitants and relief conditions (in pleura involvement pain is connected with the respiratory movements, cough, posture).

Dysphonia:

Difficulty in speaking Hoarseness

- may be a complaint in RD

Past illnesses (continue to inquire the patient)

Some items from the patient's history could be informative:

- Frequent chills
- Epidemiological conditions (influenza, tbc)

Unfavorable labor conditions, industrial hazards

■ OCCUPATIONAL - chronologic order

EXPOSURE:

```
pipe fitters (ASBESTOS)
farming - (FARMERS LUNG)
military - (BERYLLIOSIS)
```

Hazards, Harmful habits

TRAVEL – far east (PARAGONIMIASES)
south America (BRUCELLOSIS)
Africa (MALARY)

DRUGS – nitrofurantoin, amiodarone (interstitial lung disease)

HABITS - tobacco, nose drops, cocaine

FAMILY HISTORY

• EMPHYSEMA AT AN EARLY AGE -CONSIDER ALPHA - 1 ANTITRYPSIN

- RECURRENT RESPIRATORY INFECTIONS
 AND STERILITY IN A YOUNG ADULT
 MALE CONSIDER CYSTIC FIBROSIS,
 IMMOTILE CILIA OR YOUNG'S
 SYNDROME
- · PULMONARY NODULE AND HYPOXEMIA
 - CONSIDER OSLER WEBER RENDU

General and local examination

- Posture effort of ventilation
- Cyanosis (skin color)
- Clubbing
- Weight
- Respiratory rate
- Pattern of breathing
- Respiration type
- Shape of thorax
- Hospital setting

Effort of Ventilation. Pathological symptoms:

- Patient appears uncomfortable. Breathing seems voluntary.
- Accessory muscles are in use, expiratory muscles are active and expiration is not passive any more.
- The degree of negative pleural pressure is high.
- The respiratory rate is increased.

Cyanosis

 Slightly bluish, grayish, slatelike, or dark purple discoloration of the skin due to presence of abnormal amounts of reduced hemoglobin in the blood

CYANOSIS

Peripheral – HANDS, FEET – warming decreases CYANOSIS – decreased cardiac output

- Central LIPS, TONGUE, SUBLINGUAL right to left shunts, respiratory insufficiency
- Pseudo cyanosis blue pigments in skin -AMIODARONE
 CRIT CARE NURS 13:66-72, 1993

So, Central Cyanosis -

 may result from pulmonary dysfunction, the mucous membrane of conjunctiva and tongue are bluish (hypooxigenation due to respiratory insufficiency)

Central Cyanosis - tongue is bluish



Peripheral cyanosis

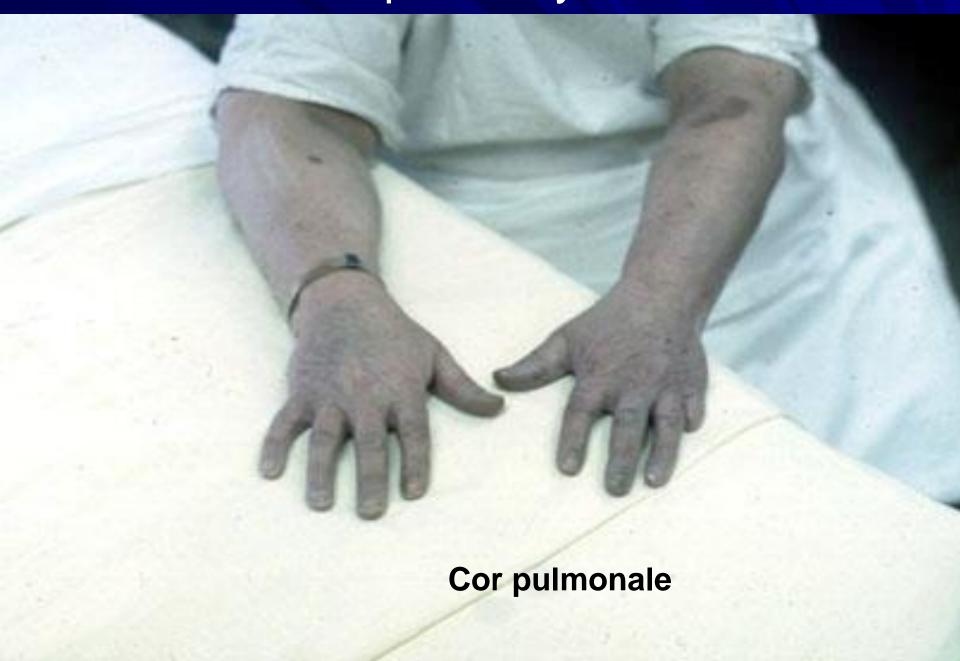



BLUE BLOATER

Weight

- Emaciation cachectic
 - Malignancy
 - Tuberculosis
 - Obese: Sleep apnea syndrome

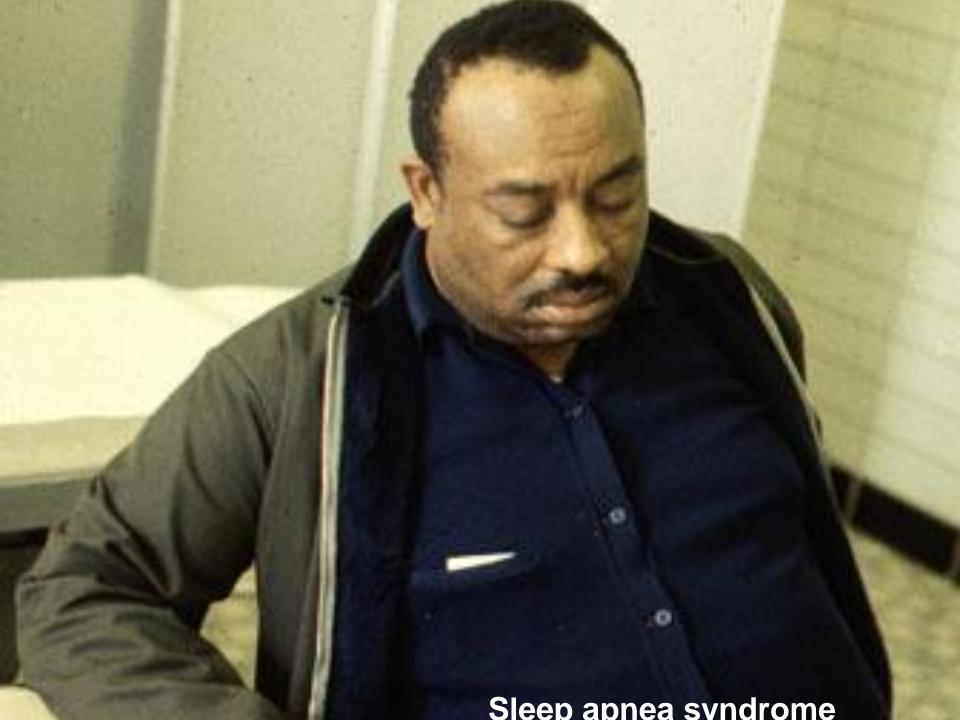

Clubbing - shape of the fingernails

In clubbing, there is widening of the anteroposterior and lateral diameter of terminal portion of fingers and toes giving the appearance of clubbing.

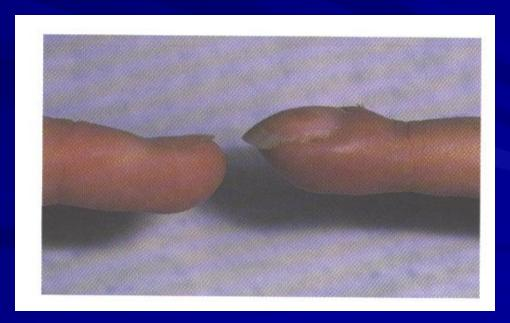

CLUBBING

- Is due to enlargement of the connective tissue in the terminal phalanges of the fingers >toes due to peripheral hypooxygenation
- Painless
- The angle between the nail and skin is greater than 180[®].
- The perinail skin is stretched and shiny.
- There is fluctuation of the nail bed.
- Usually fingers are like "drum sticks"

Clubbing

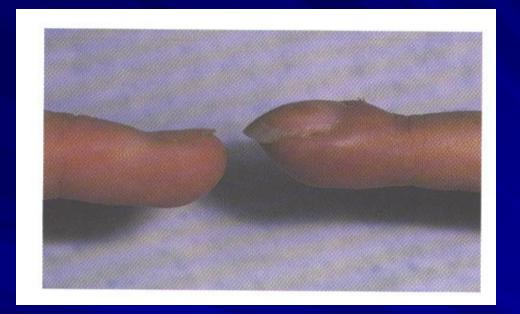

Hereditary

Interstitial Fibrosis

Tumor

Bronchiecstasis

Heart Disease

Endocarditis

CLUBBING



SCHAMROTH'S SIGN – LOSS OF THE SUBUNGUAL ANGLE

CLIN CHEST MED 8:287-298,1987

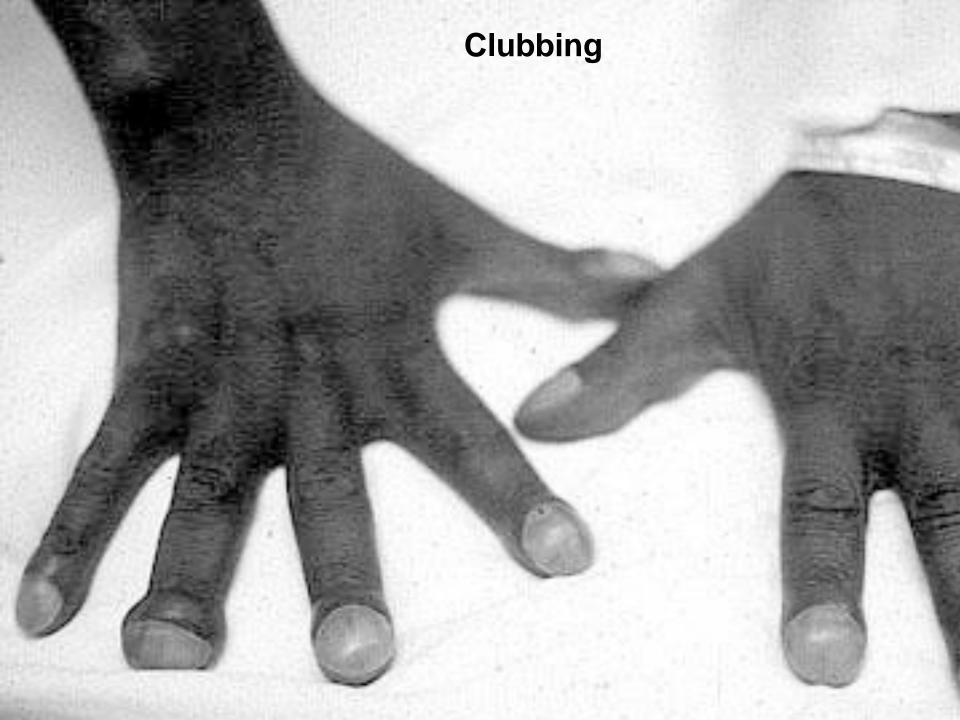

Significance: Clubbing Observed In:

- Intrathoracic malignancy: Primary or secondary (lung, pleural, mediastinal)
- Suppurative lung disease: (lung abscess, bronchiectasis, empyema)
- In chronic respiratory insufficiency, due to dystrophic changes in peripheral tissues
- Diffuse interstitial fibrosis: Alveolar capillary block syndrome
- In association with other systemic disorders

Respiratory rate

- Must be appreciated by counting the movements of the chest or the abdominal wall, with patient being unaware of this procedure.
- Count the breaths while you "check the pulse"
- Normal number of respiratory movements
 12 to 20 per minute at rest, in newborn
 40-45; during sleep- 11-14.

Respiratory Rate

- Bradypnea: rate less than 8 per minute
- Tachypnea: rate greater than 20-25 per minute

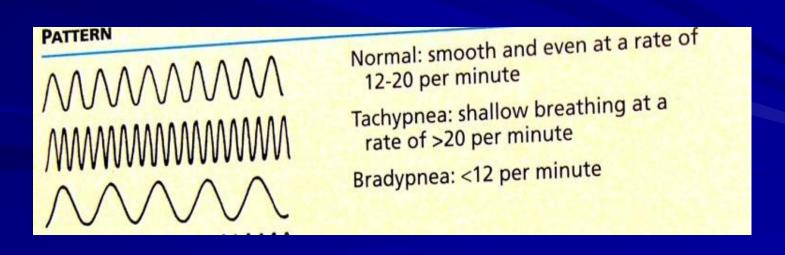

Rapid shallow breathing is due to:

- narrowing of the lumen of small bronchi,
- decreased in the respiratory surface of the lungs, pleuritic pain;
- insufficient depth of breathing.
- rapid deep breathing it mostly occurs after exercise, or due to acidosis (Kussmaul)

Slow respiration could be met in:

• inhibition of the respiratory centre (intracranial pressure, meningitis, edema of the brain),

toxic effects on the brain ~ coma.

Abnormal Pattern of Breathing

- Kussmaul's
- Cheyne Stokes
- Biot's
- Grocco's
- Sleep apnea

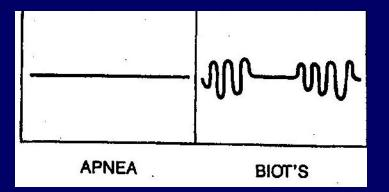



Kussmaul's:

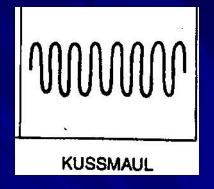

Deep and slow respiration with marked noisy respiratory movements.

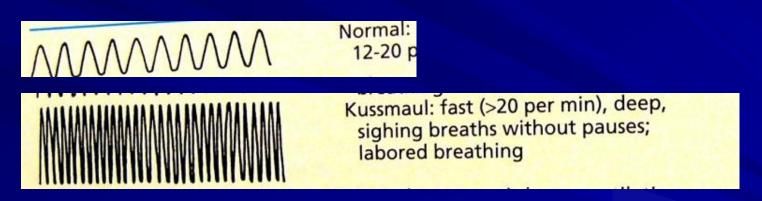

■ METABOLIC ACIDOSIS

Cheyne-Stokes' s



- periods of apnea (no breathing), followed by noiseless shallow respiration, which quickly deepens, becomes noisy to attain its maximum at the 5-7 inspiration, then gradually slows down to end with a new short respiratory pause.

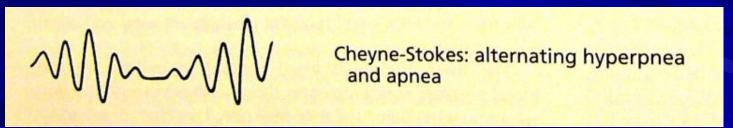

CONGESTIVE HEART FAILURE – DRUGS – CEREBRAL

Biot's respiration

BIOT'S

 rhythmic but deep respiratory movements which alternate with long respiratory pauses.



Biot's or cluster: disorganized sequence of breaths with irregular periods of apnea

■ INCREASED INTRACRANIAL PRESSURE – DRUGS- MEDULLA

Grocco's

- it is like the Cheyne-Stokes's one, but instead of respiratory pause we have a weak shallow respiration.

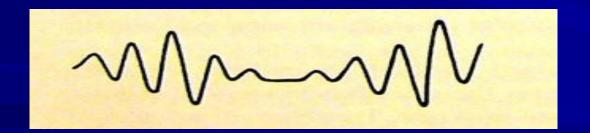

APNEA - CARDIAC ARREST

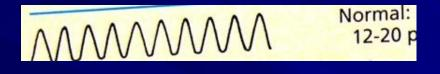



Respiratory types:

- Thoracic (costal) respiratory movements are carried out mainly by the contraction of the intercostal muscles. Chest broadens, than narrows. It is mostly characteristic for women.
- Abdominal respiratory movements are carried out mainly by the diaphragmal muscles. In Inspiration – the diaphragm contracts and lowers, the abdominal wall displaces anterior. In expiration - diaphragm muscles are relaxed, abdominal wall returns back (usually met in men).
- Mixed aged persons, in some pathological conditions.

DO NOT FORGET THE TRACHEA

TRACHEAL DEVIATION

- TRACHEAL TUG (OLIVERS SIGN) DOWNWARD DISPLACEMENT OF THE CRICOID CARTILAGE WITH VENTRICULAR CONTRACTION OBSERVED IN PATIENTS WITH AN AORTIC ARCH ANEURYSM
- TRACHEAL TUG (CAMPBELL'S SIGN) DOWNWARD DISPACEMENT OF THE THYROID CARTILAGE DURING INSPIRATION – SEEN IN PATIENTS WITH COPD
- May be displaced, usually by pleural effusion

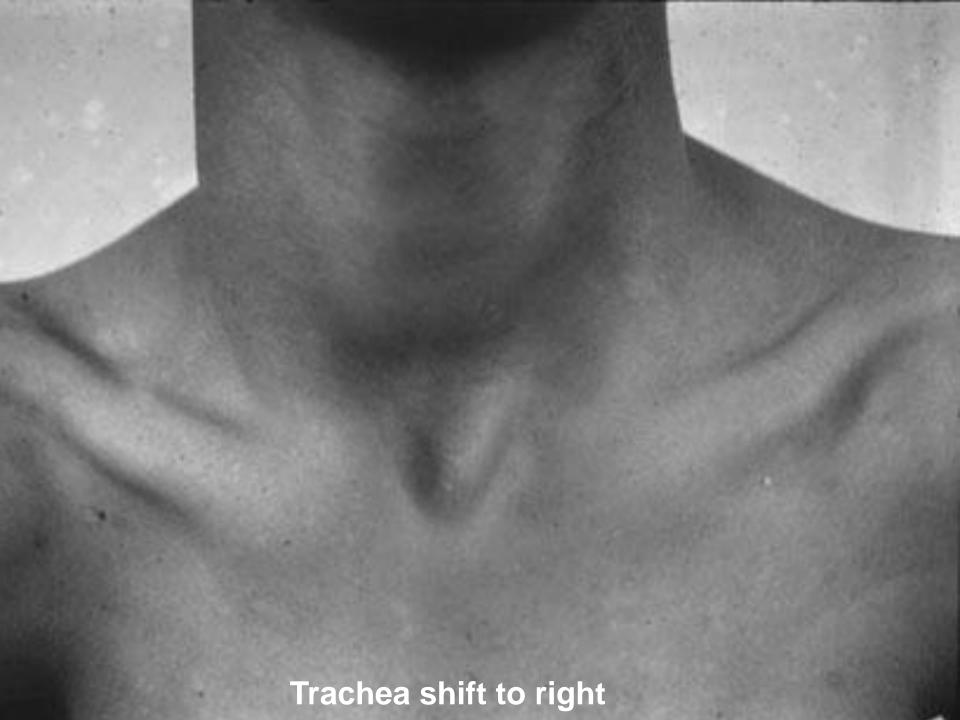

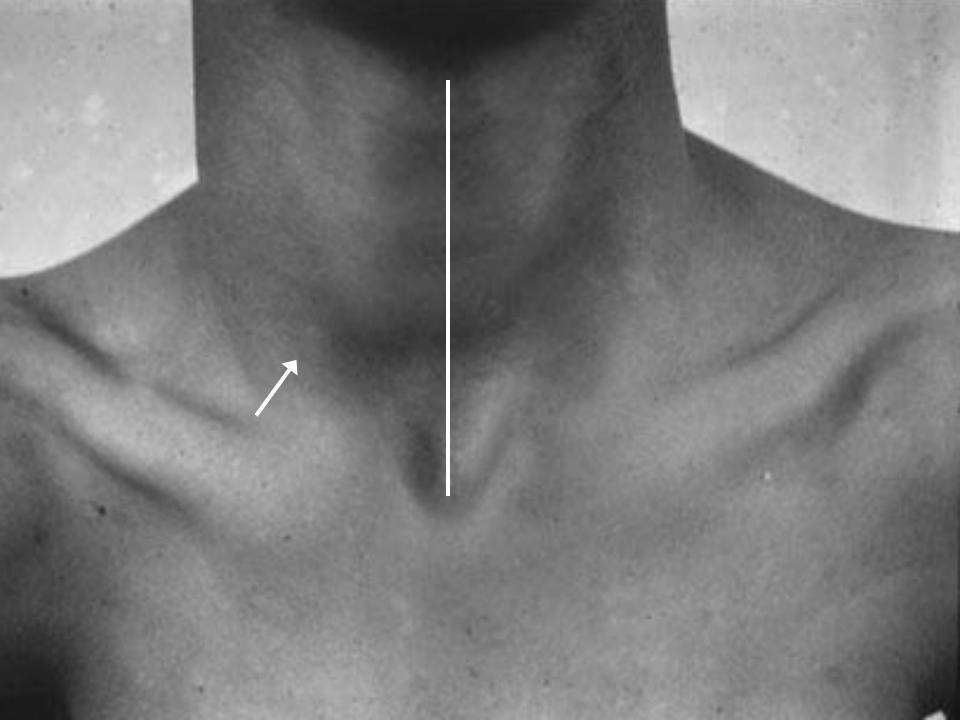

Tracheal Position: Mediastinum

- Lateral shift: The mediastinum can be either pulled or pushed away from the lesion
 - Pull: Loss of lung volume (Athelectasis, fibrosis, agenesis, surgical resection, pleural fibrosis)
 - Push: Space occupying lesions (pleural effusion, pneumothorax, large mass lesions)
- Any deviation of the mediastinum is abnormal

Resting Size and Shape of Thorax

- Normal configuration
- Barrel chest
- Paralytic chest
- Rachitic chest
- Foveated chest
- Pectus excavatum
- Gibbus
- Deformations of the spine
- 1. Cyphosis
- 2. Lordosis
- 3. Scoliosis

Normal configuration

Appreciate AP and TR diameters, position of the clavicles, supra- and subclavicular fosses, ribs, shoulders, blades

Normal Chest has:

- Symmetrical right and left sides
- Clavicles and blades are at one level
- Supraclavicular fosses equally pronounced.
- To appreciate the type of the chest we must press the thumbs against the costal arch.

There are 3 normal

chest forms:

1. Normosthenic chest -

in persons with normosthenic constitution; a cone whose bottom is directed upward. Anterior-posterior diameter of the chest is smaller than the lateral (transverse) one.

Epigastric angle nears 90°.

The ribs are moderately inclined.

Chest is about the same height as the abdominal part of the trunk.

2. Hypersthenic chest -

in persons with hypersthenic constitution; it has a shape of cylinder. The anterior-posterior diameter of the chest is about the same as the lateral (transverse) one.

Supraclavicular fosses are absent.

Epigastric angle exeeds 90°.

The ribs in the lateral parts are nearly horizontal.

The thoracic part of the trunk is smaller than the abdominal one.

3. Asthenic chest

in persons with asthenic constitution. It is elongated, narrow.

Both anterior-posterior and transverse diameters are smaller than normal; supra- and subclavicular fosses are pronounced.

Epigastric angle is less 90°.

The ribs are more vertical at the sides.

The chest is longer than the abdominal part of the trunk.

PATHOLOGICAL types of the chest:

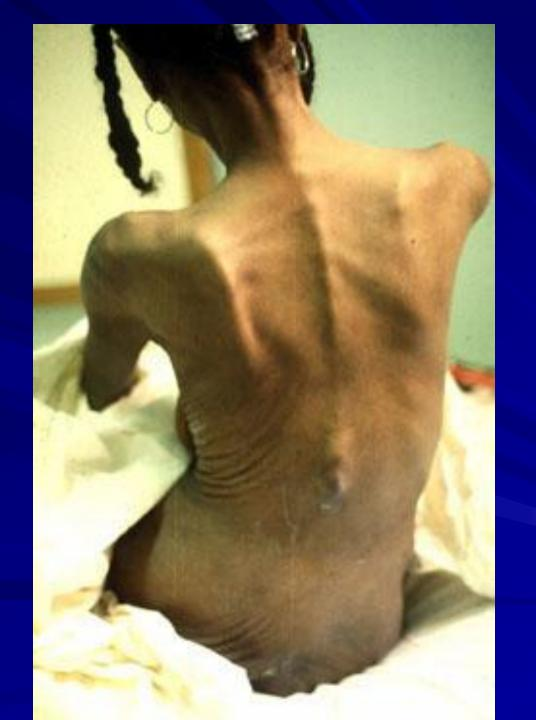

Gibbus

Emphysematous (barrel) chest

it is more like the hypersthenic one in its shape, but differs from it by

its barrel-like configuration.

- Intercostal spaces are enlarged;
- ribs are almost horizontal,
- supra- and subclavicular fosses are prominent.

It is characteristic in chronic lung's emphysema, when volume of the lungs increases.

So, WHAT IS A BARRELL CHEST?

- Thoracic index ratio of the anteroposterior to lateral diameter normal 0.70 – 0.75 in adults
- >0.9 is considered abnormal
- NORMALS ILLUSION
- COPD

AM J MED 25:13-22,1958

BARREL CHEST

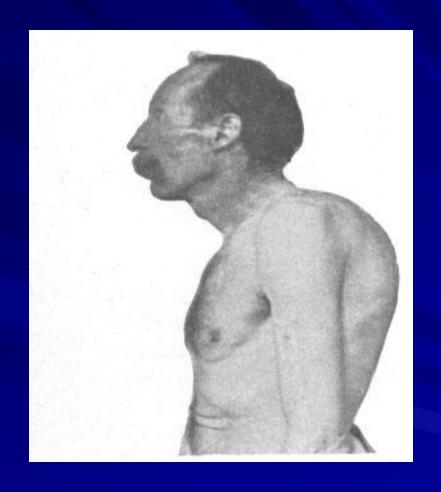

Barrel Chest

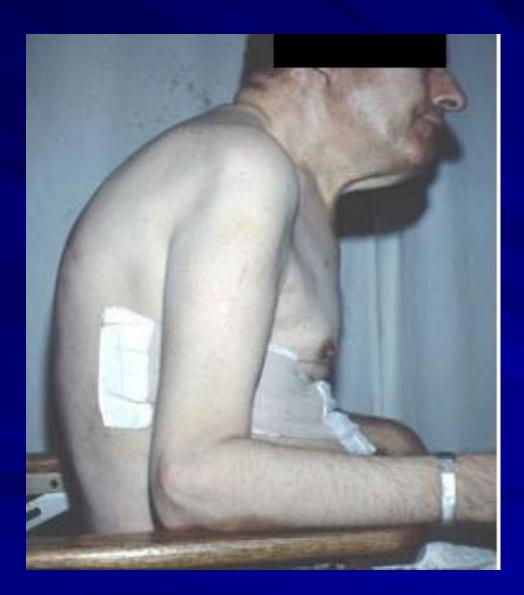

AP Diameter = Transverse Diameter

Rachitic chest-pectus carnatum (pigeon chest).

- It has a marked greater anteriorposterior diameter compared with the transverse one, due to the prominence of the sternum (like a keel of a boat).
- The lateral surfaces as if pressed on both sides, the ribs meet at an acute angle at the sternal bone.
- The costal cartilages thicken like beads at point of their transition to bones ("Rachitic beads").

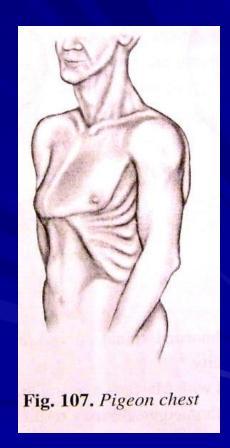

Funnel chest – pectus excavatum

- It has a funnel-shaped depression in the lower part of the sternum.
- It can be regarded as a result of abnormal development of the sternum or its prolonged compression in the childhood.



Paralytic chest

usual for general asthenia, pulmonary tbc, pneumosclerosis.

During examination can be observed:
Atrophy of the chest, asymmetry of the clavicles and dissimilar depression of the supraclavicular fosses along with typical signs of an asthenic chest.

Shoulder blades are not at the same level.

Foveated chest

■ Is almost the same as the funnel chest, only the depression is found in the upper and the middle parts of the anterior surface of the chest (occurs in syringomyelia).

Types of Deformation of the spine:

Scoliosis - lateral curvature of the spine;

Cyphosis - backward curvature of the spine;

Lordosis - forward curvature of the spine.

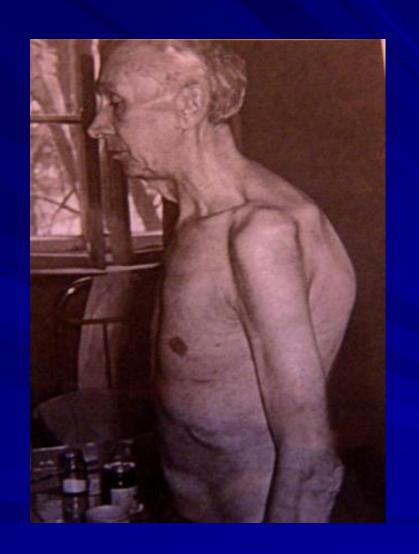

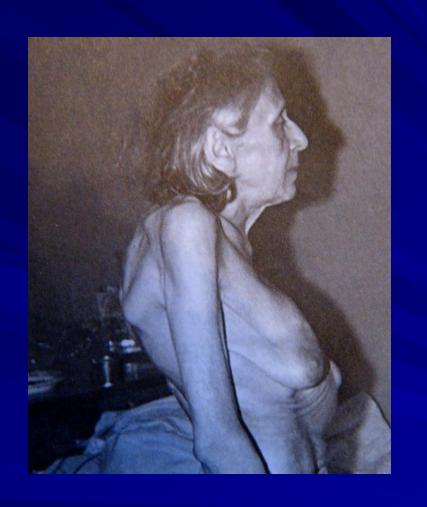

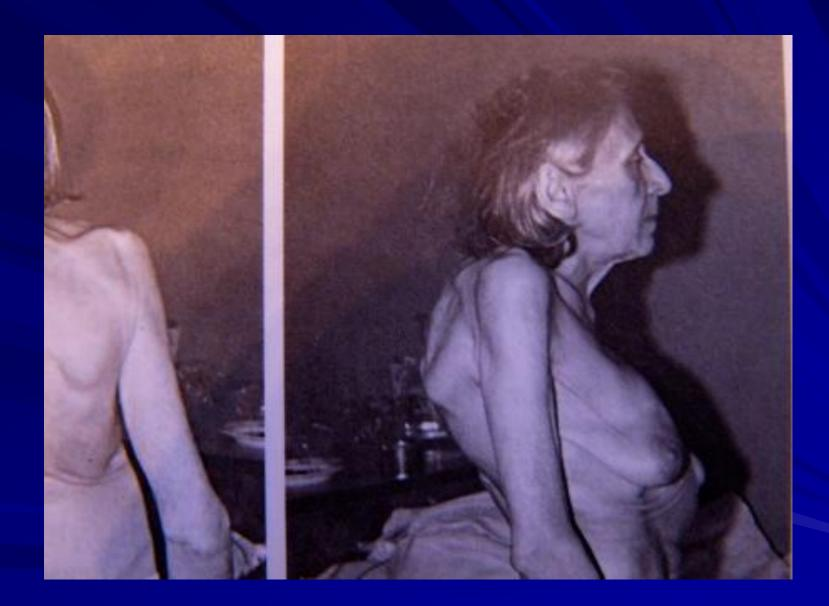

Chest Expansion

- Asymmetrical chest expansion is abnormal
 - The abnormal side expands less and lags behind the normal side
 - Any form of unilateral lung or pleural disease can cause asymmetry of chest expansion
- Global expansion decrease

PALPATION OF THE CHEST

CHEST PALPATION

has the goal to identify:

- Thoracic elasticity.
- Tender, pain areas. Carefully palpate any area with lesions.
- Thoracic expansion how hemithoraxes are participating in respiratory act (symmetrically or unilateral lagging of one of them).
- Tactile fremitus (vocal fremitus).

Thoracic elasticity

- Is evaluated by pushing the hands, placed on opposite sides of the thorax, towards each other (antero-posterior; right lateral side-left lateral side)
- Thoracic elasticity is decreased in lung's emphysema.

Tender, pain areas

- their presence suggested a disease located in the chest wall – muscles inflammation, nevritis, broken ribs etc.
- You should check for them anteriorly, on lateral sides, posteriorly

THORACIC EXPANSION

Asymmetry in expansion of the chest can be detected during inspection and palpation of the thorax

During prompted inhalation observe the movement of both hemi thoraxes

Asymmetry may suggest Pleural effusion, pneumothorax, pneumonia, hydrothorax, pleural thickening, atelectasis

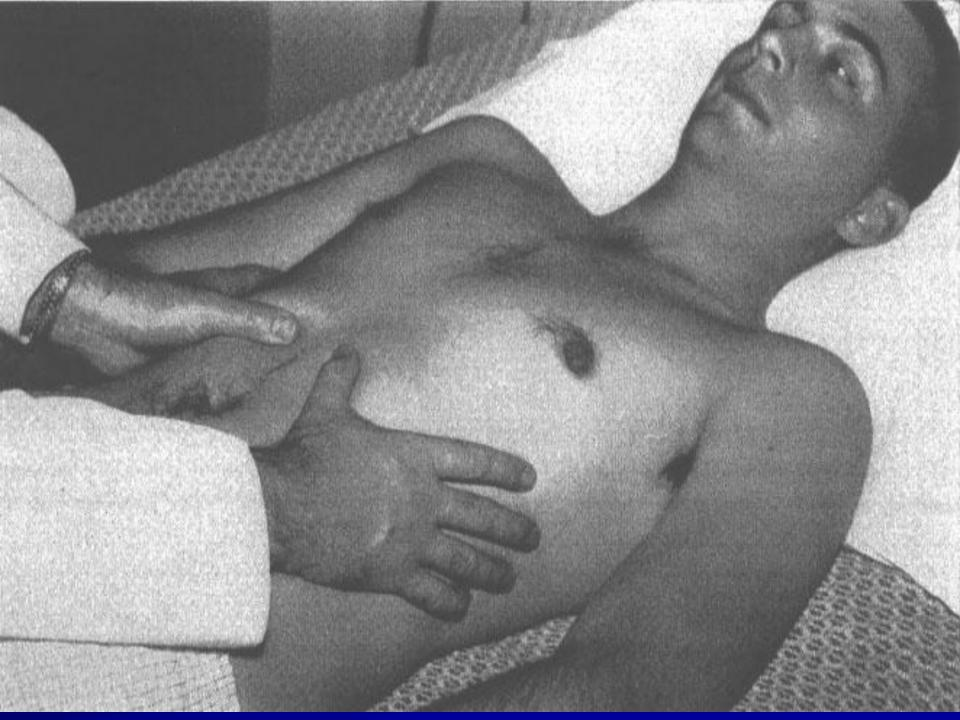

Thoracic expansion

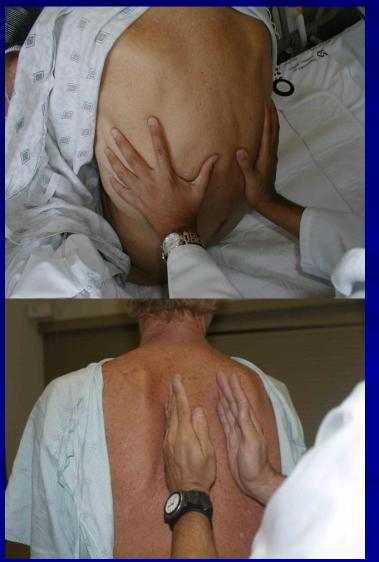

Tactile fremitus (vocal fremitus)

- refers to the palpable vibrations transmitted through the broncho-pulmonary system to the chest wall when the patient speaks.
- A thrill or vibration which is felt on the clinicians hand while resting on the patients chest wall at the same time the patient speaks 99 1-2-3
- Symmetry may be seen in normals
- Asymmetry is abnormal

Method

of tactile fremitus identifying:

■ Ask the patient to repeat the words ninetynine, one-one-one; put your palms on the symmetrical areas of the chest wall, using surface of the hand, and appreciate the vibrations produced by the sound waves.

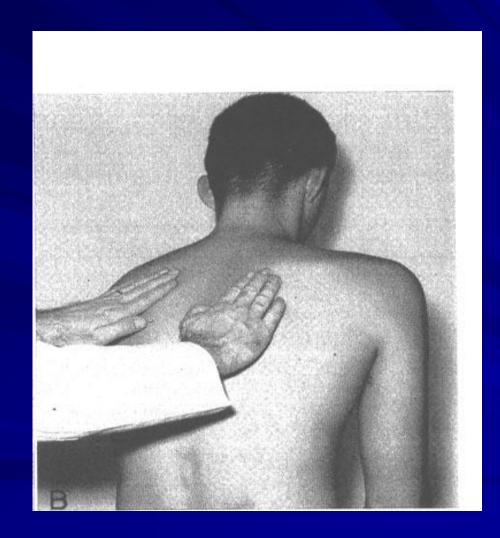

Points for identifying Tactile fremitus

Anteriorly:

Under the clavicles (position of the hands -

like butterfly)

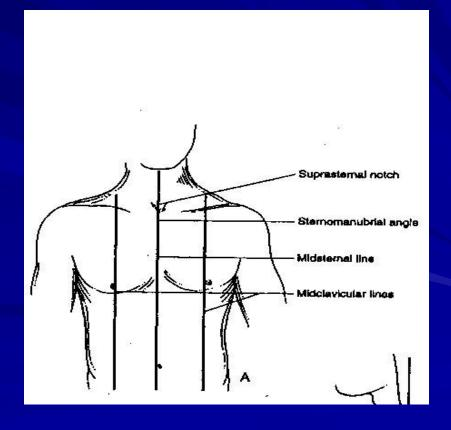

Lateral sides

Hands are placed strictly vertical with distal falanga in the axillary fossa

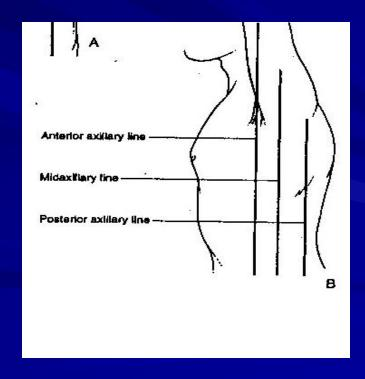

Posterior side

- Over the scapulae, fingertips should achieve the clavicles
- Between the scapulae, hands are vertical,
- Under the scapulae hands are placed horizontally

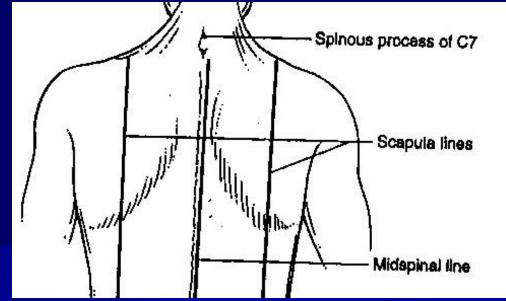

 Asymmetrical voice transmission points to disease on one side

Palpation should be done by placing the palms on the symmetrical parts of the chest.

Vocal fremitus is more prominent in the interscapular area than in the lower lung fields, and on the right side.

Fremitus is *decreased* or absent

- Soft patient's voice
- Very thick chest wall

Tactile fremitus. Pathological *decreased* or absent

■ Emphysema (in emphysema we have distension of the air spaces and excessive accumulation of air in them; and we know that air is a worse medium for sound waves conduction).

Accumulation of the fluid in pleural cavity (pleural effusion) – over the fluid vocal fremitus is decreased; Gas, air accumulated in the pleural cavity (pneumothorax) – over the air vocal fremitus is decreased;

Obstructed bronchus (obstructed athelectasis) - sound waves are blocked by the obstruction and are not conducted to the chest wall.

Tactile Fremitus is increased in:

- Thin patient's chest wall
- Consolidation of the lung tissue an infiltration, a dense process (tumor, pneumonia, tbc); a solid medium is a better conductor for sound waves.
- Air cavity in the lung, communicated with a large bronchus; in this case the cavity is playing the role of a resonant box, amplifying the sounds.

PERCUSSION

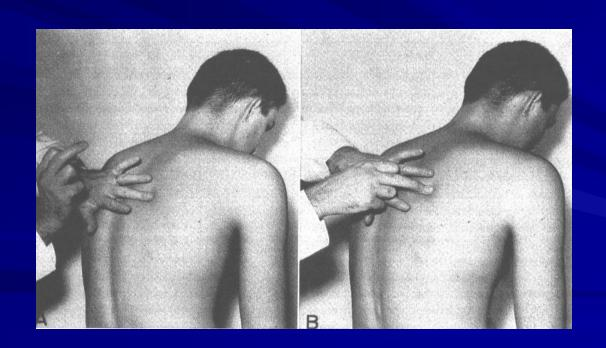

PERCUSSION

- Percussion is a method of examination using short strikes over the body.
- Percussion sets the chest wall and underlying tissues into motion, producing audible sounds.
- It helps to determine if the underlying tissues are air-filled, fluid-filled, or solid.

It is produced on the symmetric parts of the chest over the lungs.

PERCUSSION

TWO TECHNIQUES

- DIRECT BLOW LANDS DIRECTLY ON THE CHEST
- INDIRECT PLESSIMETER USUALLY THE MIDDLE FINGER

THREE TYPES

- COMPARATIVE
- TOPOGRAPHIC
- AUSCULTATORY

METHODS OF PERCUSSION

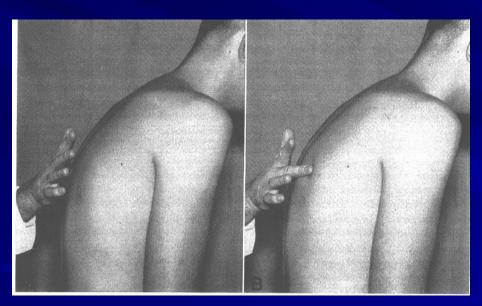

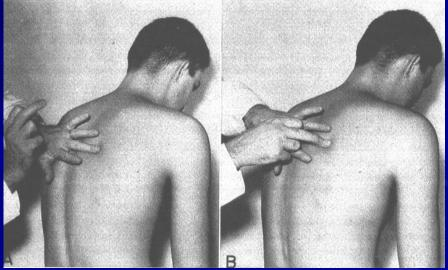

DIRECT

INDIRECT
DISEASE A MONTH 41;643-692:1995

Indirect Technique (main one):

- The doctor should hyperextend the middle finger of the left hand (the pleximeter finger).
- Press the left hand firmly on the surface.
- Position of your right hand should be quite close to the surface with the hand cocked upward.
- The right middle finger should be flexed (plexor), it will strike quick the pleximeter with the tip, no pad.
- Strike twice, than move on.

There are 2 types of percussion:

Comparative percussion - is used to determine the type of percussion note over the lungs comparatively, in symmetrical regions.

■ Topographic percussion — is used to determine the topography of the lungs.

Comparative percussion

Over the lungs Must be identified resonant sound

Points for comparative percussion

- Anteriorly:
- 1. Over the clavicles
- 2. The clavicles
- 3. 1st intercostal space
- 4. 2nd intercostal space

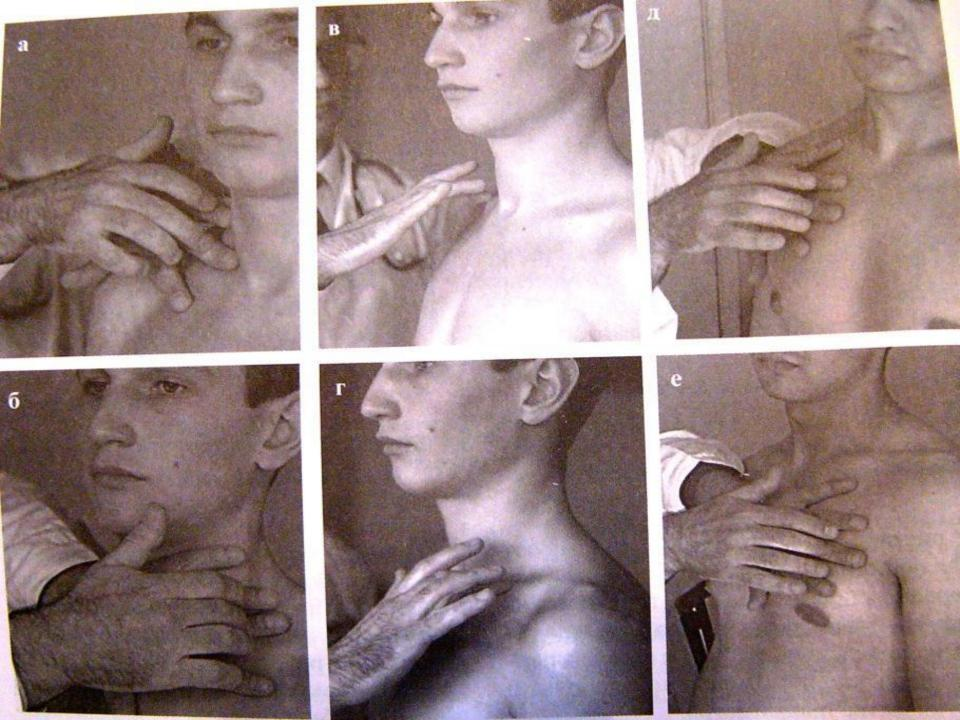

Lateral sides

- In the axillary fossa (the plesimeter is placed strictly vertical with distal falanga in the fossa; should strike the distal falanga)
- Lower the previous point with 1 intercostal space
- Lower the previous point with 1 intercostal space more

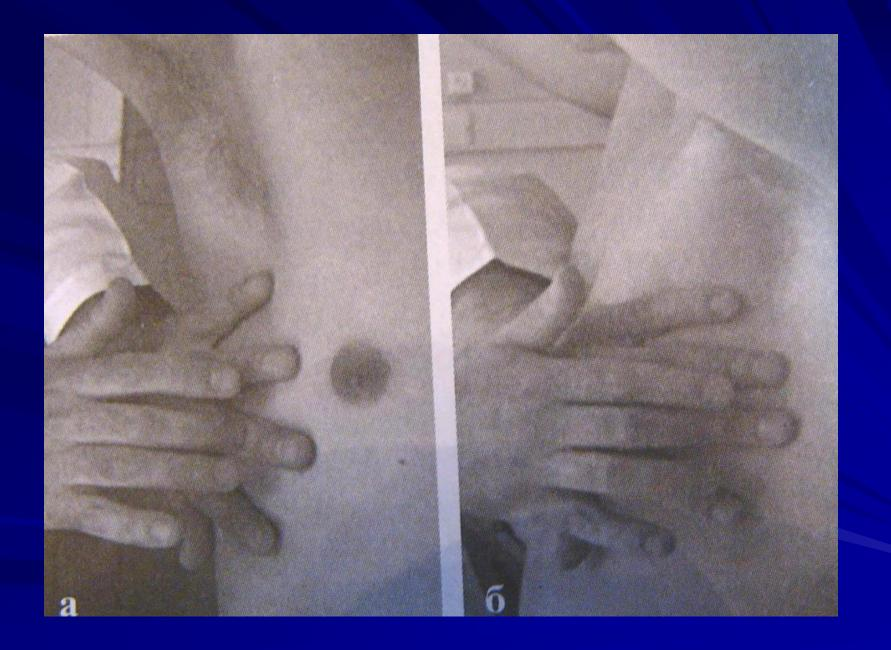

Posterior side

- Over the scapulae, plesimeter is placed horizonrally
- Between the scapulae, plesimeter is placed parallel to the spine 2 points,
- Under the scapulae plesimeter is placed horizontally

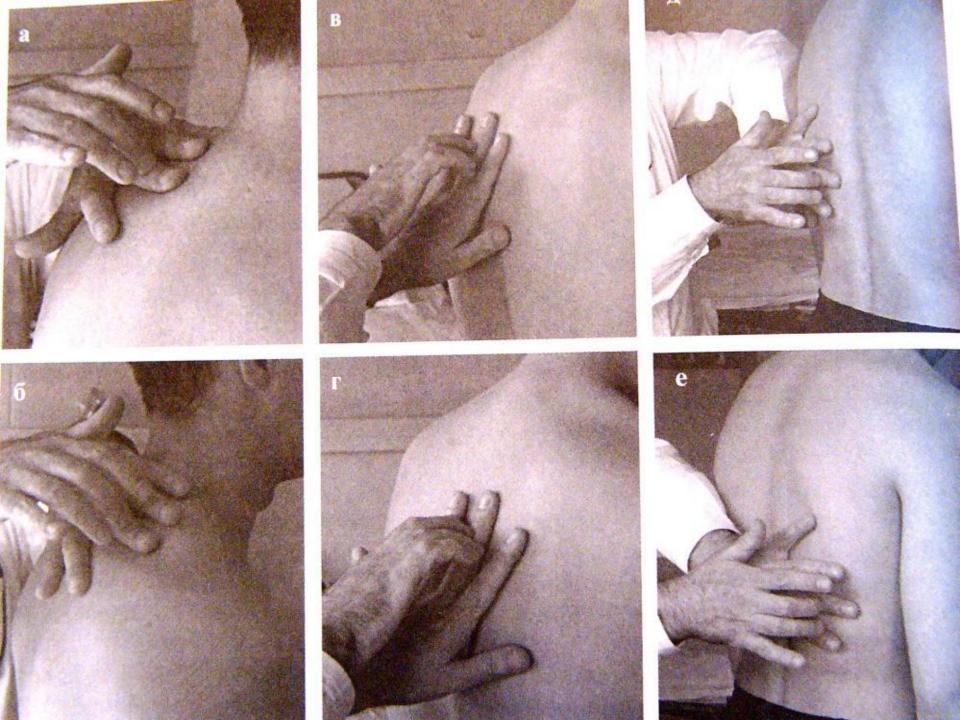

Percussion notes (sounds)

Classification

- Resonance
 - Normal
- Hyperresonance
 - Emphysema
- Tympany
 - Cavity , pneumothorax
- Dullness
 - Hydrothorax, atelectasis
- Flatness
 - Massive Hydrothorax, massive atelectasis

1. Resonance (pulmonary sound)

loud, low pitched;

Lung's sound in percussion in healthy subjects:

- Resonance
- Slight dullness in some areas (upper, right, back) due to thickness of muscles and skeletons

2. Slight dullness

It is a sound between resonance and dullness.

Is heard over the heart covered by lungs

Pathology: more profound lung consolidations – tbc, cancer, pneumonia, or in the III stage of lobar pneumonia.

3. Duliness

- soft, medium short sound; is normally appreciated over the liver.

Dullness replaces resonance when fluid or solid tissue replaces air-containing lung or occupies the pleural space beneath your percussion fingers:

- Lobar pneumonia
- Big tumor
- Fibrous tissue
- Large pleural effusion (including empyema)
- Hemothorax

4. Hyperresonance

- very loud, low pitched, long sound; as if striking a box.
- In emphysema (because of increased amount of air in lung),
- Traube's space
- General Hyperresonance may be heard over the hyperinflated lungs asthma fit.
- Unilateral *Hyperresonance* suggests a small pneumothorax.

4. Tympany

loud, high pitched, long sound; is normally appreciated over gastric air or intestine (a cavity with air).

Is identified over large pneumothorax.

5. Flat sound-

soft, high short; is normally appreciated over thigh.

- The sound is flat or dull in pleural effusion

6. Tympany with metallic sound

-- is appreciated over a superficial big cavity, more than 8 cm in diameter, with thick walls.

7. Dullness with tympanic sound

is appreciated in lobar pneumonia, I and III stage.

Topographic lung percussion

- Is used rarely,
- Its aim is to establish the lung borders:

- 1.) Upper borders of the lungs
- 2.) Lower borders of the lungs and
- 3.) Shifting range of bottom of lung (3-10 cm)

Topographic percussion -normal data

1.) Upper borders of the lungs:

- superior anterior apices borders (normal level - over the clavicles 3-4 cm)
- superior posterior apices bord. (normal level
 - at the level of the VII th cervical vertebra)
- Kroenig's area (perpendicular to m.trapezius: normal dimension – 6-8 cm)

2.) Lower borders of the lungs:

Topographical lines for lungs percussion

- Parasternal
- Midclavicular
- Anterior axillary line
- Midaxillary line
- Posterior axillary line
- Scapular line
- Paravertebral line

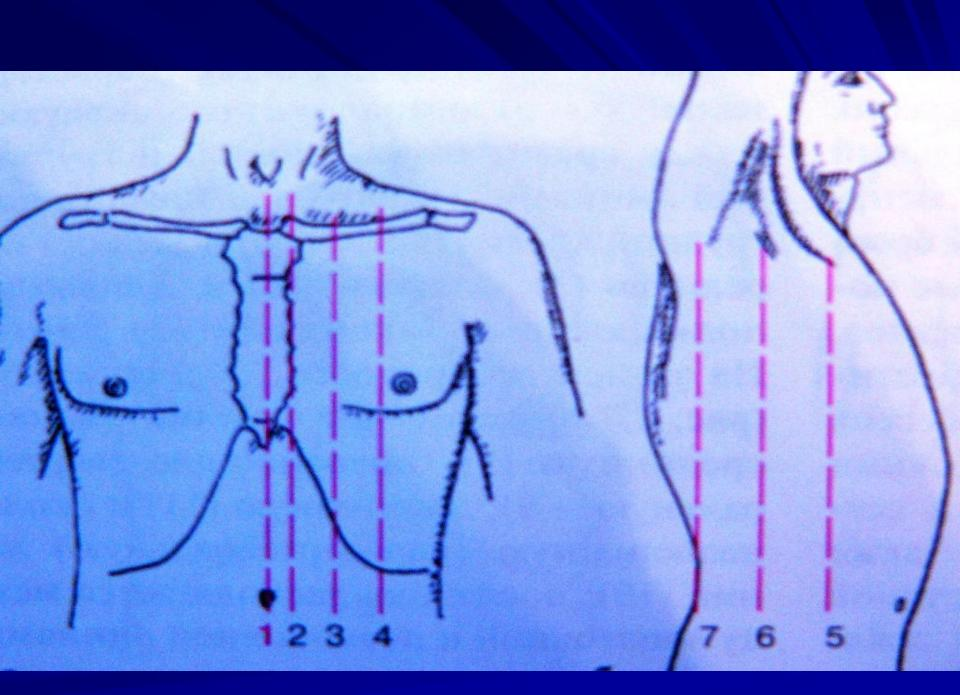

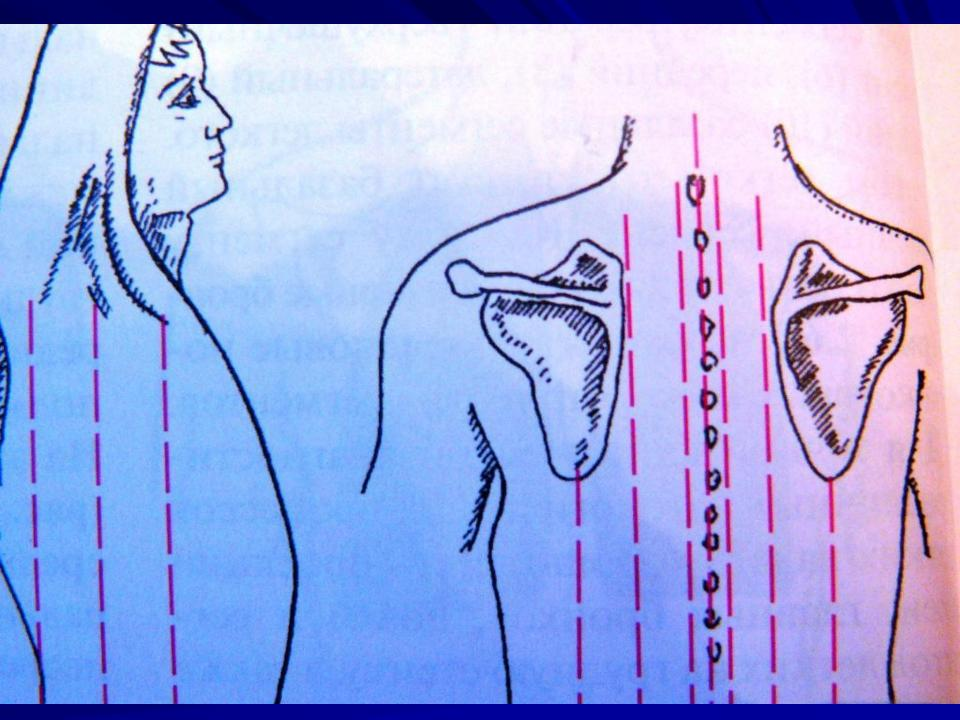

Normal position of the lower borders of the lungs:

- Parastermal line
- Midclavicular line
- Anterior axillary line
- Midaxillary line
- Posterior axillary line
- Scapular line
- Paravertebral line

Right

5th i/c sp

6th i/c sp

7th i/c sp

8th i/c sp

9th i/c sp

10th i/c sp

11th th.vert.

<u>Left</u>

7th i/c sp

8th i/c sp

9th i/c sp

10th i/c sp

11th th.vert

3.) Shifting range of bottom of lung (DIAPHRAGMATIC EXCURSION)

Normal excursion – 3 till10 cm (on midaxillary line)

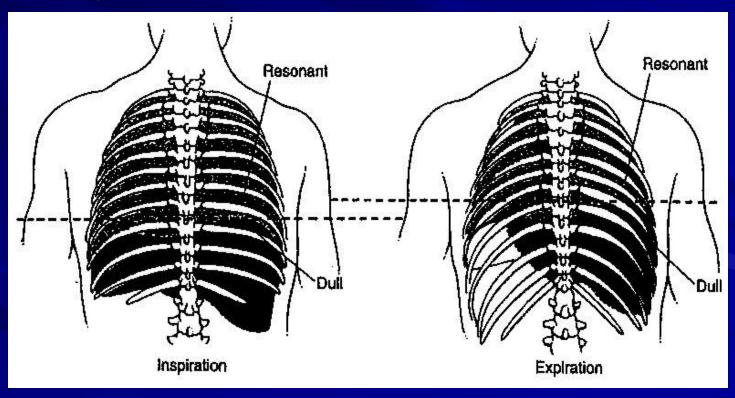

DIAPHRAGMATIC EXCURSION

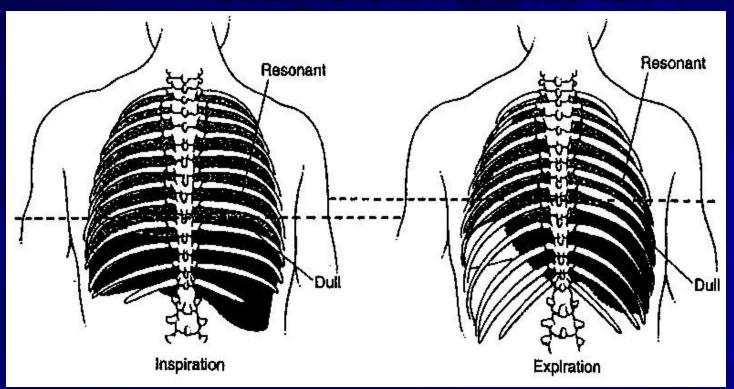

Transition point between dullness and resonance at full inspiration and expiration

Diaphragmatic excursion (Shifting range of bottom of lung) is the distance between these two points; NORMAL 3-6-10 CM (depends on the line where it is appreciated)

Shifting range of bottom of lung Method

Along the scapular line

To percuss bottom of lung, marking

To ask the pat. to inspire deeply and hold

To percuss bottom of lung, marking

To ask the pat. to expire deeply and hold

To percuss bottom of lung, marking

To measure the dist. between upper and lower lines

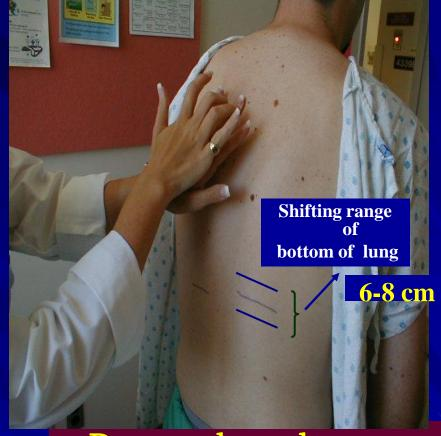

 Decreased: emphysema, atelactasis, fibrosis, pulmo. edema, pneumonia

Detected impossibly: pleura adhesion, massive hydroand pneumothorax, diaphragmatic paralysis

Pathological Changes of the upper borders of the lungs:

Elevation of the apices and widening of the Kroenig's area

in emphysema,

Lowering of the apices and decreasing of the Kroenig's area < 6 cm

- Presence of an airless area in the upper border of the lung (tbc, pneumonia, connective tissue)
- Pulmonectomia
- Lung athelectasis caused by airways obstruction

Pathological Changes of the lower lungs borders:

1. Bilateral Lowering - emphysema, bronchial asthma, splanchnoptosis;

2. Unilateral Lowering - compensatory (vicarious) emphysema;

3. Elevation:

Unilateral elevation: -

- shriveling of the lung (pneumosclerosis)
- collapse of the lung (athelectasis)
- accumulation of the fluid or air in the pleural cavity which displace the lung upwards
- enlargement of the liver or of the spleen

Bilateral elevation: in accumulation of the fluid in the abdomen